



QEEG Clinical Report

BrainLens V0.4

Report Description

Personal & Clinical Data

Name	Taravat Ghorbani	Date of Recording	2025-03-17
Date of Birth - Age	2002-07-16 - 22.9	Gender	Female
Handedness(R/L)	Left	Source of Referral	Dr Haghi
Initial Diagnosis	Depression-OCD		
Current Medication	Fluoxetine		

Dr Haghi

Denoising Information

Raw EEG



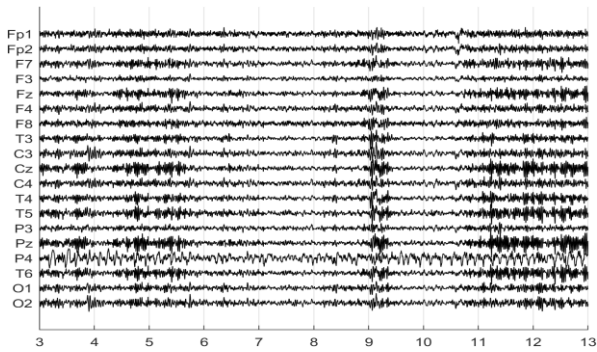

Denoised EEG



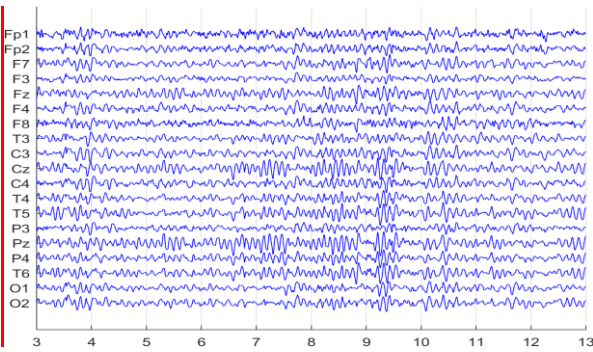

Flat Channels

Rejected Channels

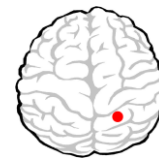

Number of Eye and Muscle Elements				Low Artifact Percentage	
Eye	0	Muscle	0		

Total Artifact Percentage				High Artifact Percentage	
					
EEG Quality		bad		Total Recording Time Remaining	270.32 sec

First Topographic Map



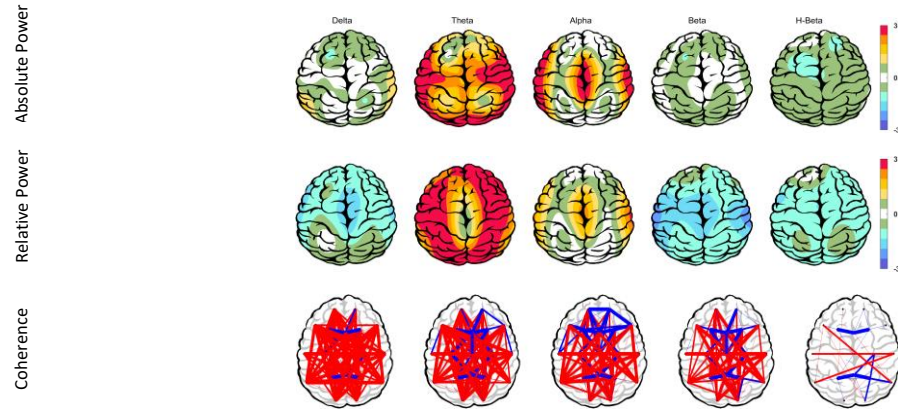

Second Topographic Map



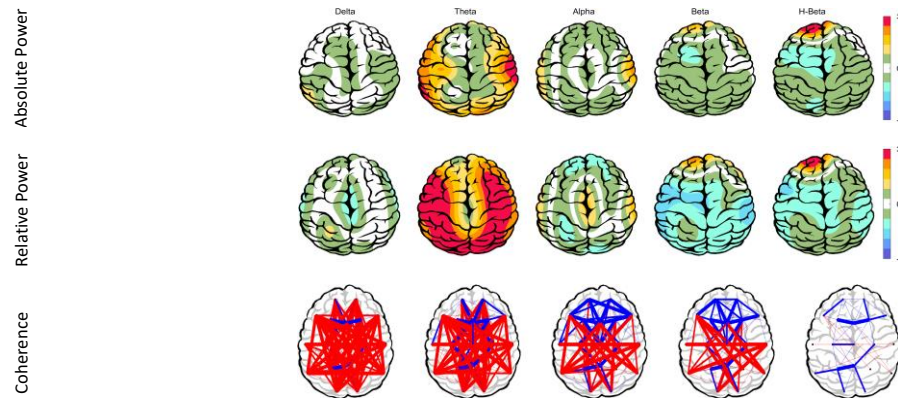

Comparsion Topographic Map



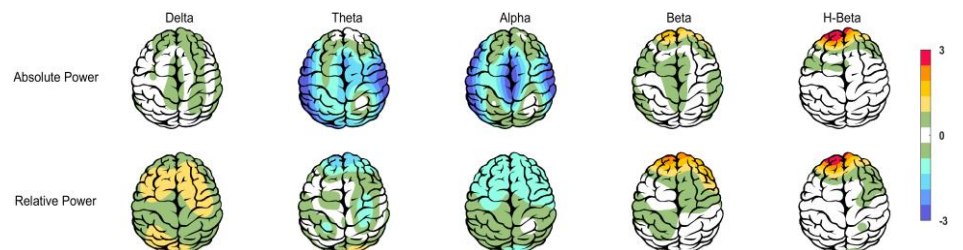

Power Spectrum



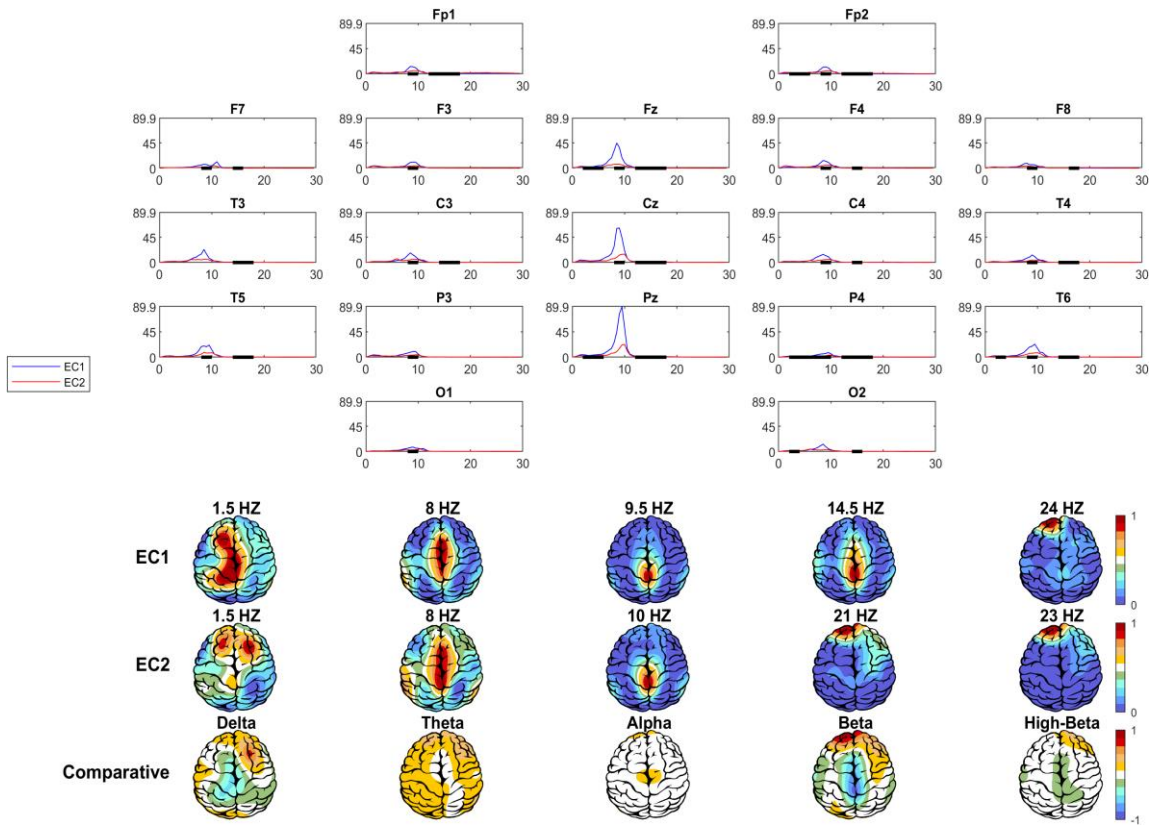

APF



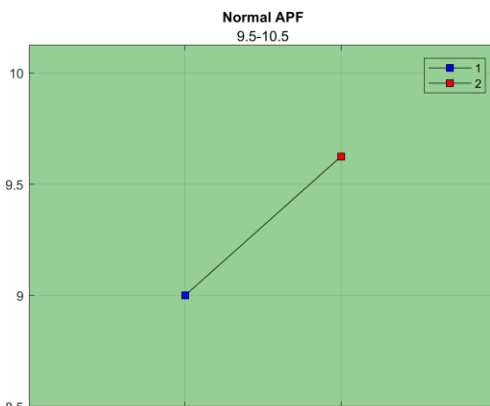

Theta Cordance-Pre



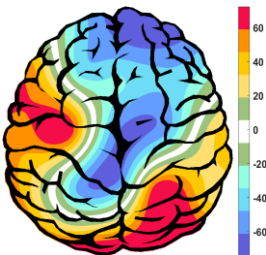

Theta Cordance-Post



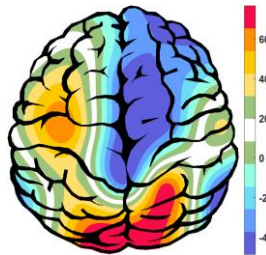

Theta Cordance Comparative

