

QEEG Clinical Report

BrainLens V0.4



Report Description



Personal & Clinical Data

Name	Elham Dinarvand	Date of Recording	2025-06-30
Date of Birth - Age	1992-09-23 - 33	Gender	Female
Handedness(R/L)	Right	Source of Referral	Dr Dinarvand
Initial Diagnosis	Chronic Panic		
Current Medication	Asentra-Buspirone-Haloperidol		

Dr Dinarvand

Denoising Information

Raw EEG



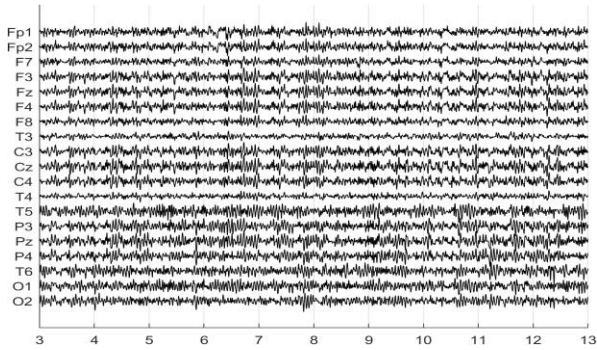

Denoised EEG



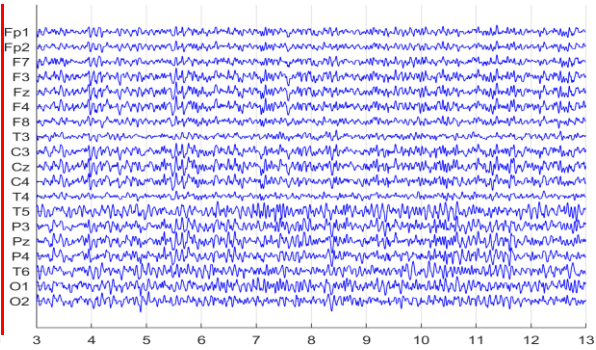

Flat Channels



Rejected Channels



Number of Eye and Muscle Elements

Eye	1	Muscle	1
-----	---	--------	---

Total Artifact Percentage



EEG Quality good

Low Artifact Percentage

High Artifact Percentage

Total Recording Time Remaining 233.96 sec

First Topographic Map



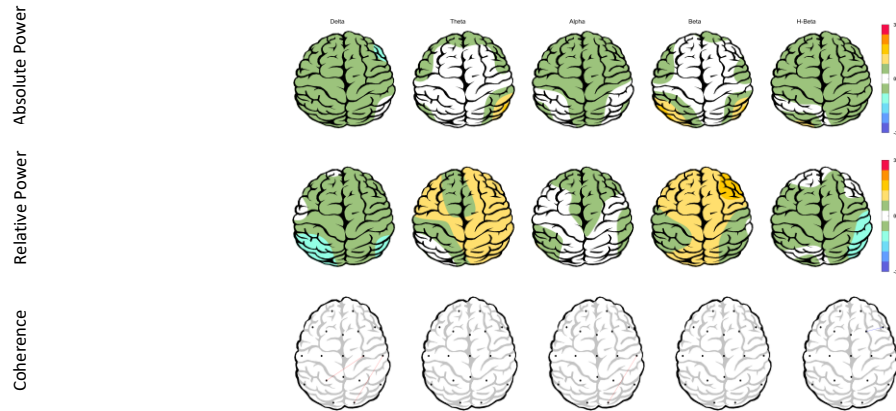

Second Topographic Map



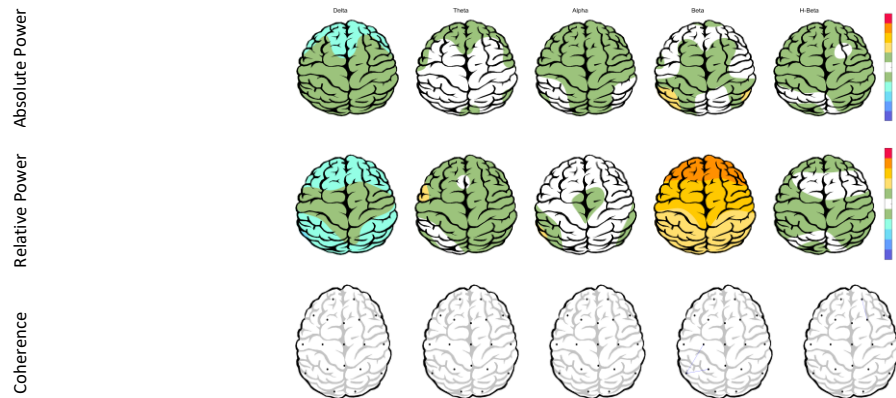

Comparsion Topographic Map



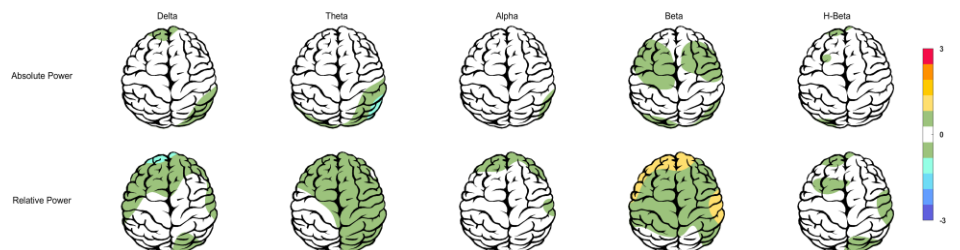

Power Spectrum



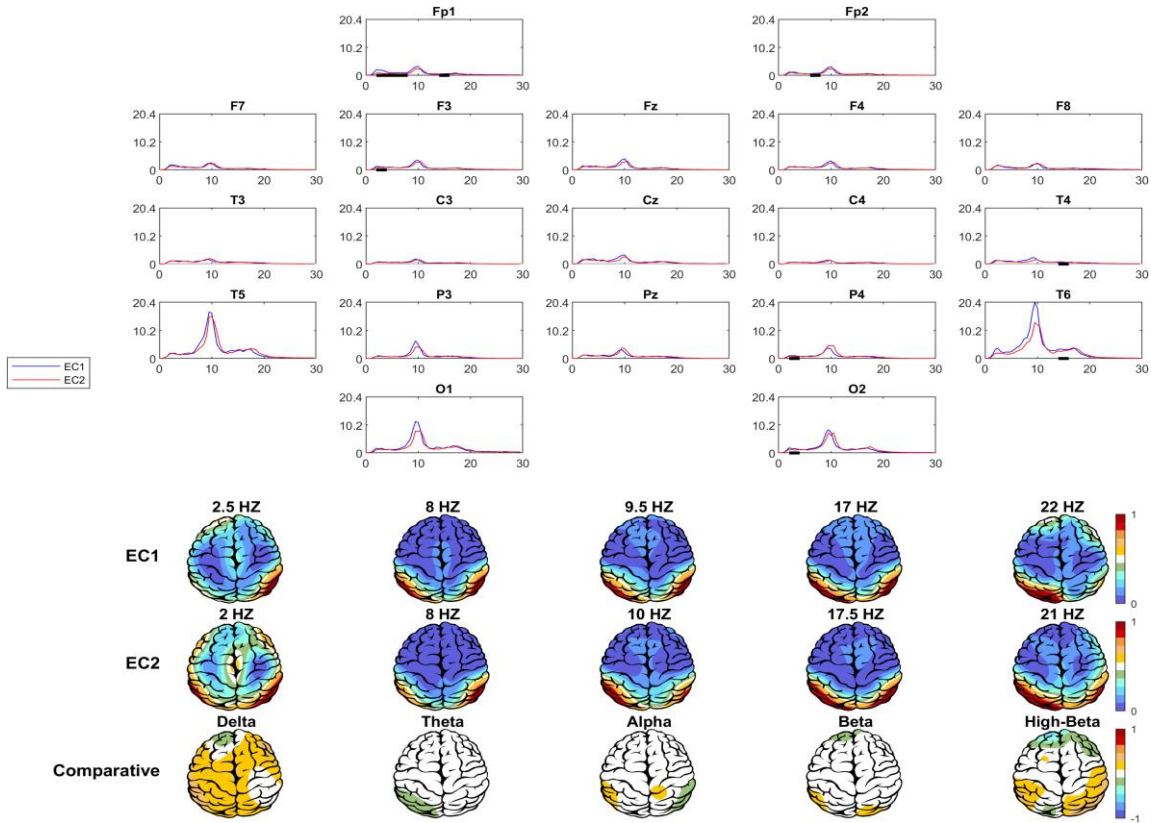

APF



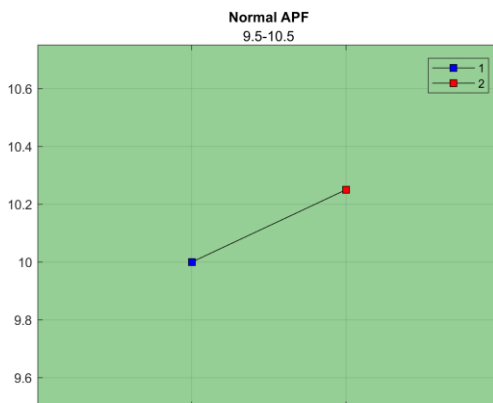

Theta Cordance-Pre



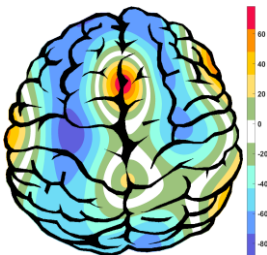

Theta Cordance-Post



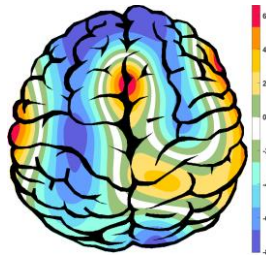

Theta Cordance Comparative

