



QEEG Clinical Report

BrainLens V0.4



Report Description

Personal & Clinical Data

Name	Milad Sabouni	Date of Recording	2025-10-11
Date of Birth - Age	2016-08-06 - 9.3	Gender	Male
Handedness(R/L)	Right	Source of Referral	Dr Dinarvand
Initial Diagnosis	L.D		
Current Medication	Aripiprazole-Attentaline		

Dr Dinarvand

Denoising Information

Raw EEG



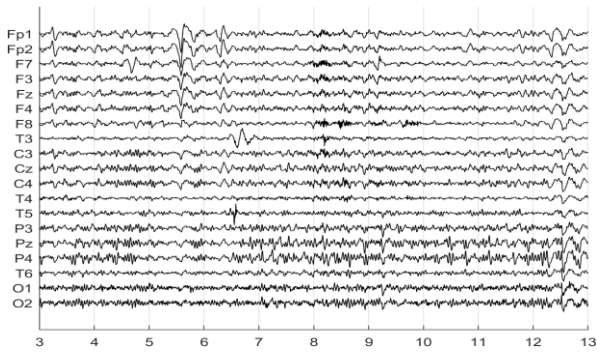

Denoised EEG



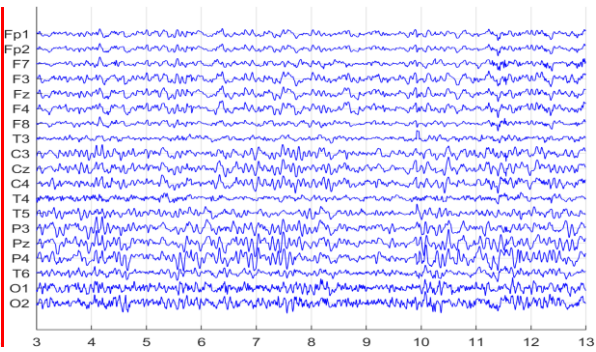

Flat Channels



Rejected Channels



Number of Eye and Muscle Elements

Eye 3 Muscle 0

Low Artifact Percentage



Total Artifact Percentage



High Artifact Percentage



EEG Quality perfect

Total Recording Time Remaining 232.58 sec

First Topographic Map



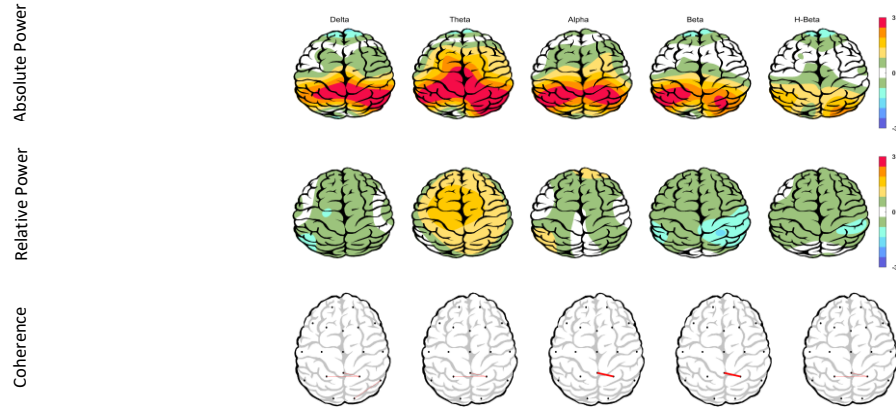

Second Topographic Map



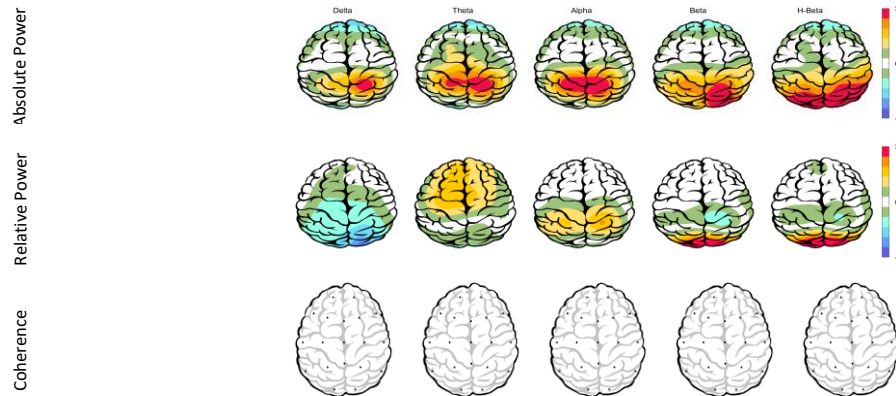

Comparsion Topographic Map



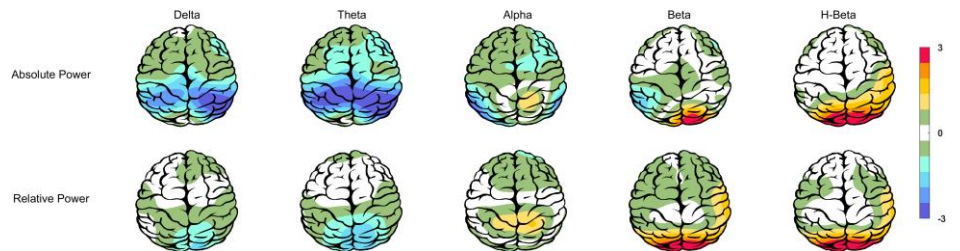

Power Spectrum



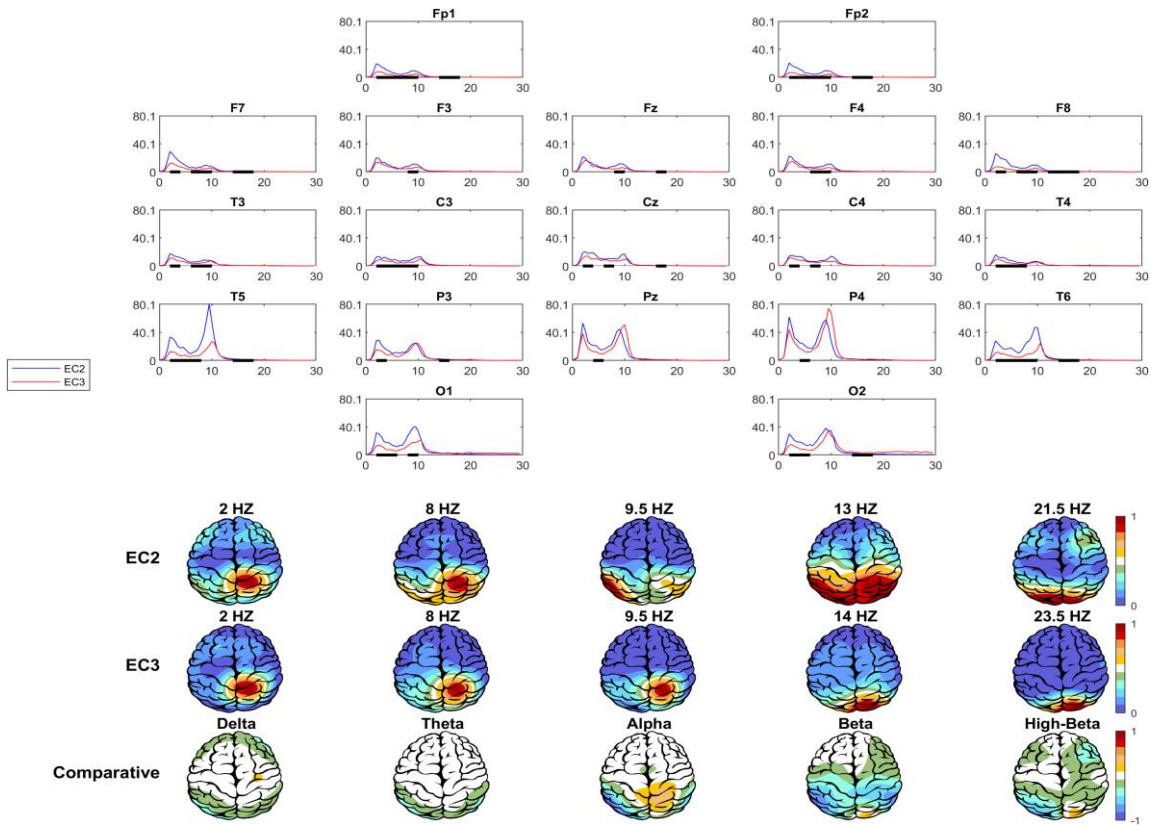

APF



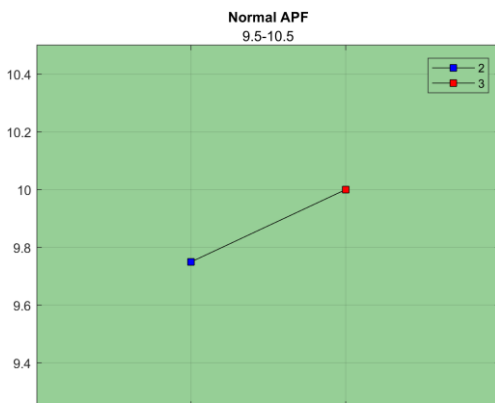

Theta Cordance-Pre



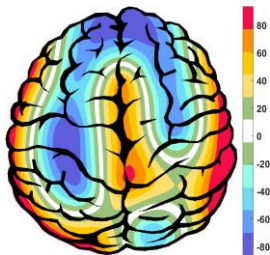

Theta Cordance-Post



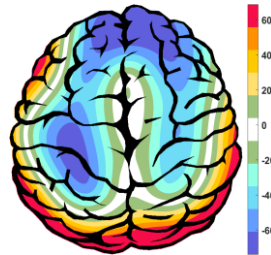

Theta Cordance Comparative

