



QEEG Clinical Report

BrainLens V0.4

Report Description

Personal & Clinical Data

Name	Khanomzar Rostamzade	Date of Recording	2025-10-15
Date of Birth - Age	1962-11-30 - 63.1	Gender	Female
Handedness(R/L)	Right	Source of Referral	Dr Nasiri
Initial Diagnosis	-		
Current Medication	Acetazolamide-Lexatal-Pranol		

Dr Nasiri

First Topographic Map



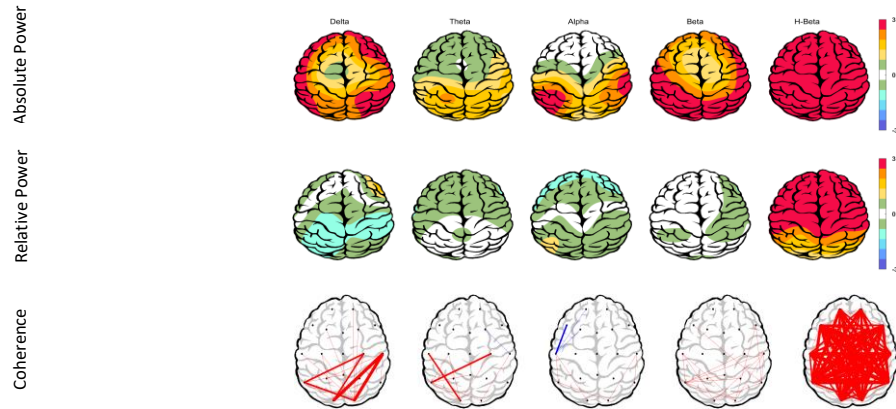

Second Topographic Map



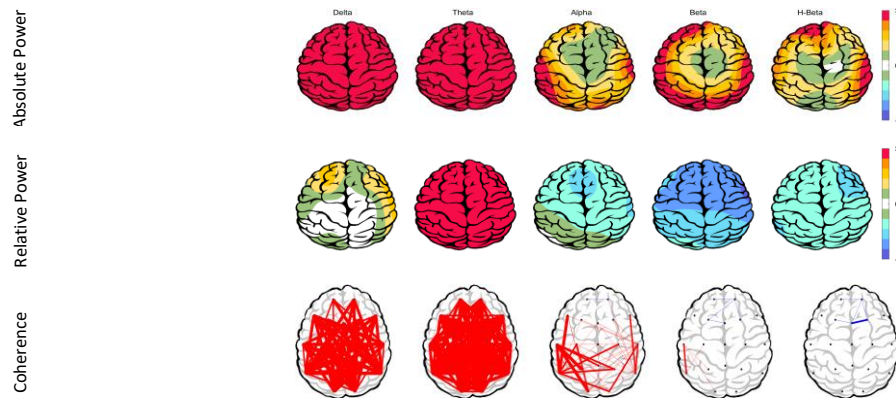

Comparsion Topographic Map



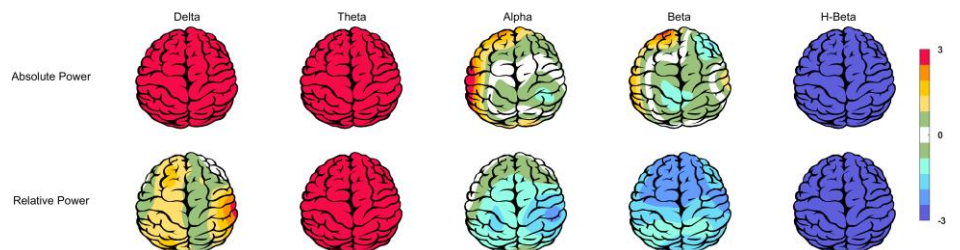

Power Spectrum



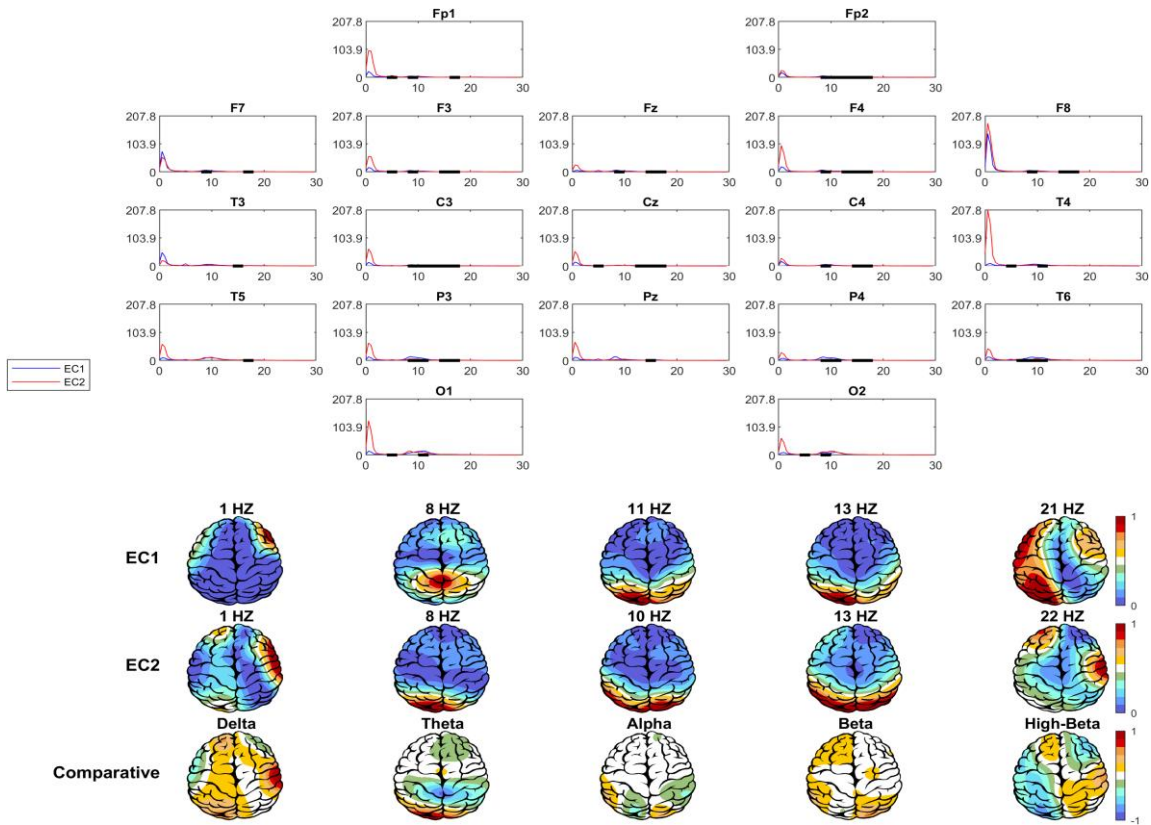

APF



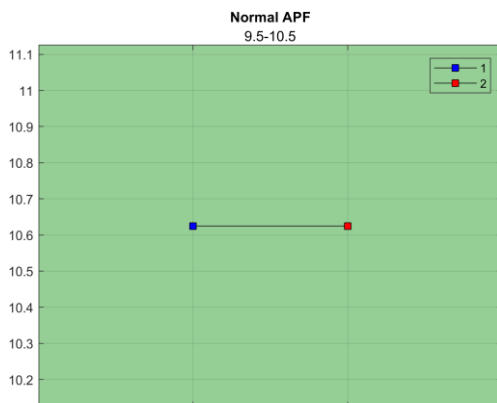

Theta Cordance-Pre



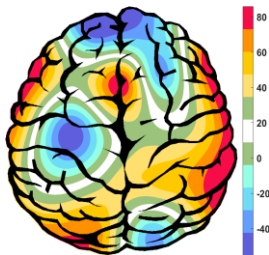

Theta Cordance-Post



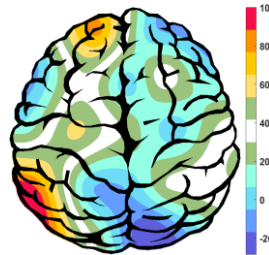

Theta Cordance Comparative

