



QEEG Clinical Report

BrainLens V0.4

Report Description

Personal & Clinical Data

Name	Mohamad Eghrari	Date of Recording	02-Nov-2024
Date of Birth - Age	06-Oct-2002 - 22	Gender	Male
Handedness(R/L)	Left	Source of Referral	Dr Seddigh
Initial Diagnosis	-		
Current Medication	Lithium Carbonate-Risperidone		

Dr Seddigh

First Topographic Map



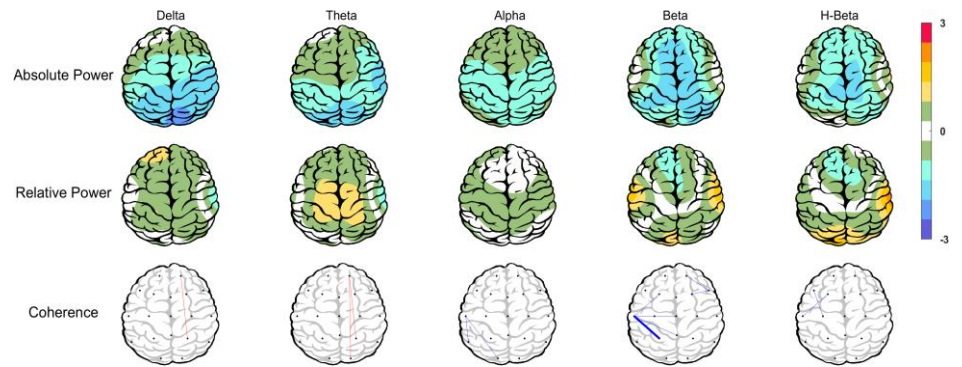

Second Topographic Map



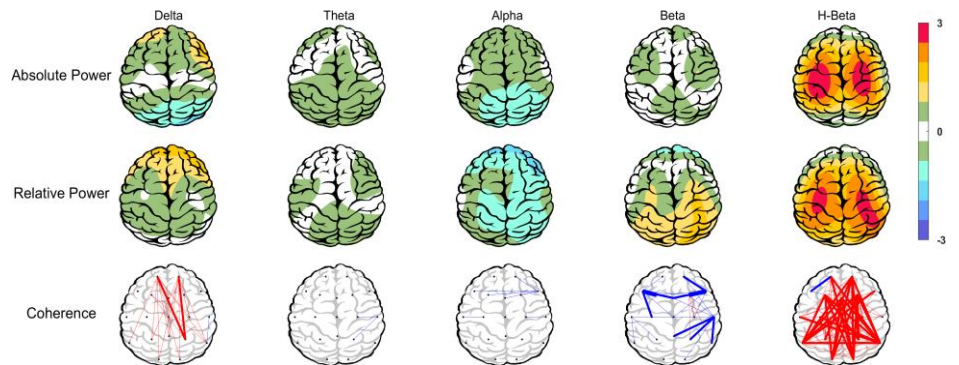

Comparsion Topographic Map



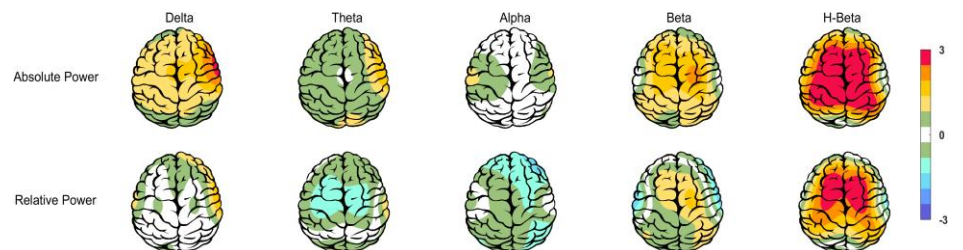

Power Spectrum



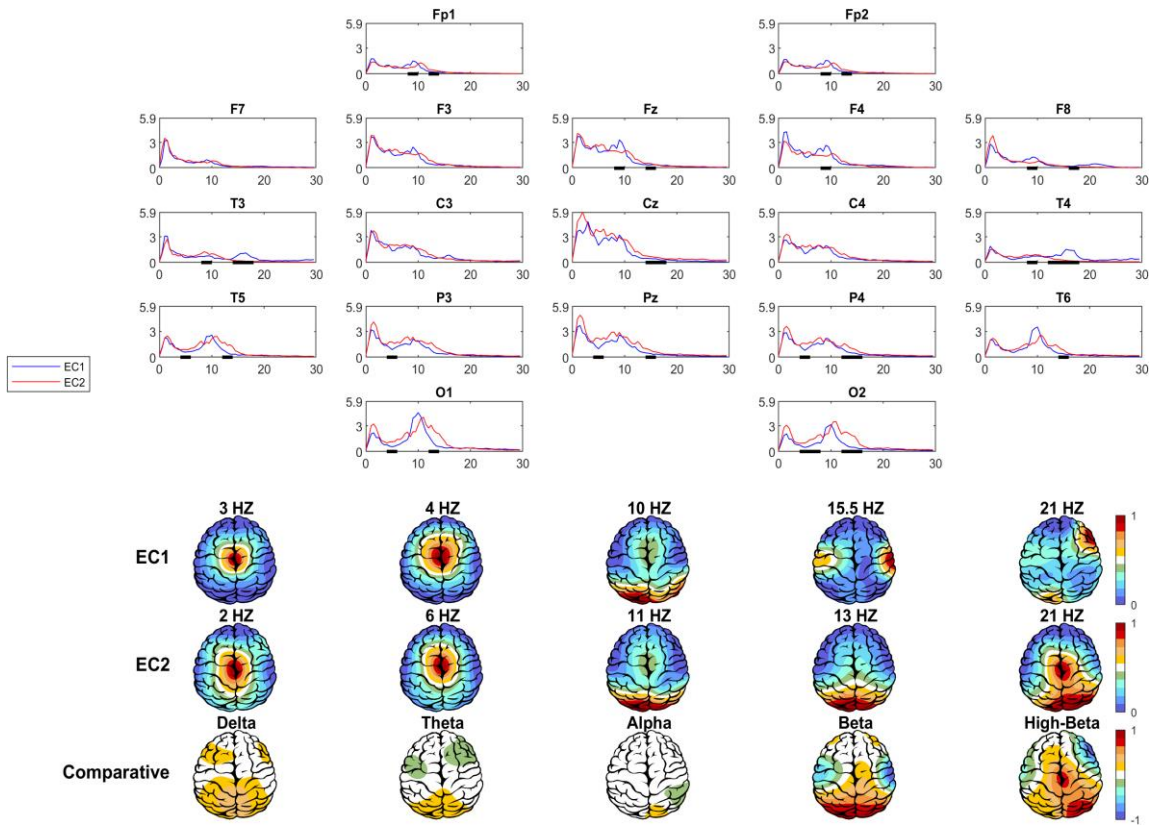

APF



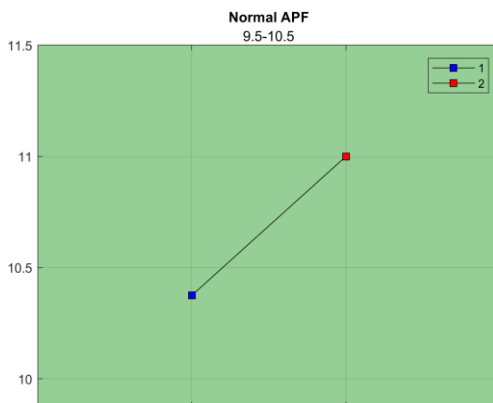

Theta Cordance-Pre



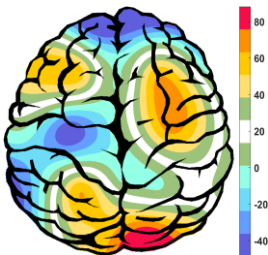

Theta Cordance-Post



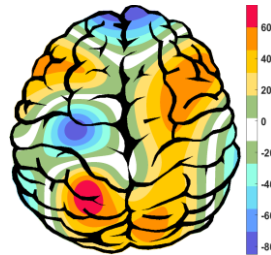

Theta Cordance Comparative

